HIV and the Brain

Chris Farnitano, MD

Noon Conference

Thursday, October 14, 2010

Learning Objectives

-Review the differential diagnosis, workup and treatment of three common presentations of central neurologic disease in AIDS:

*Dementia

*Headache

*focal neuro signs

Diffuse low attenuation periventricular white matter disease, no mass effect
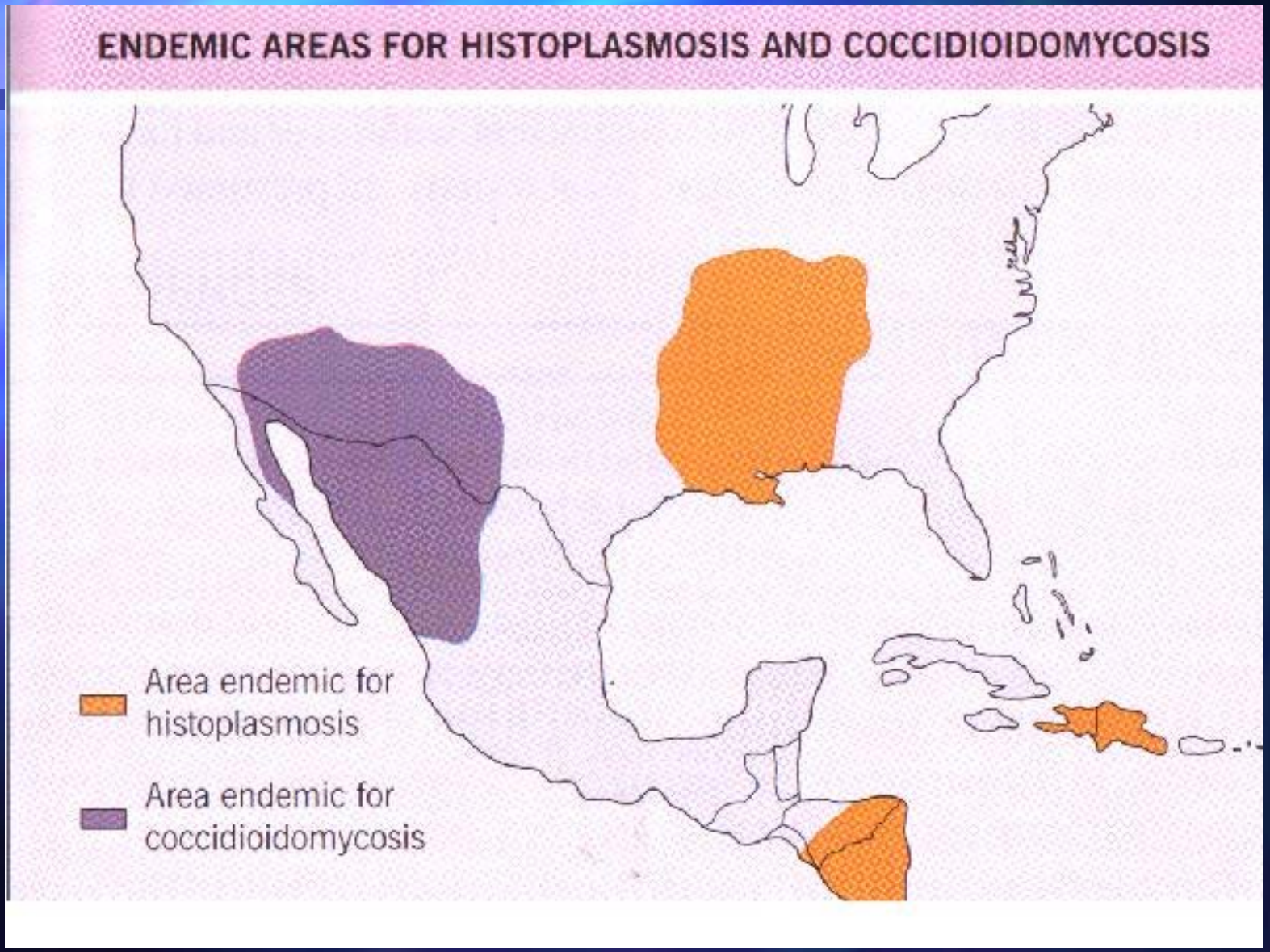
Endemic Areas For Histo and Cocci